

Iconographies



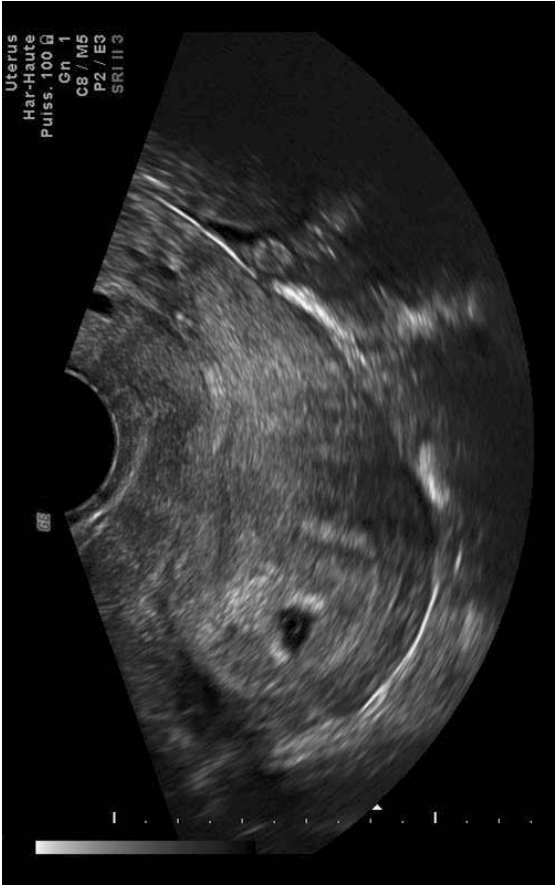

Photo 2



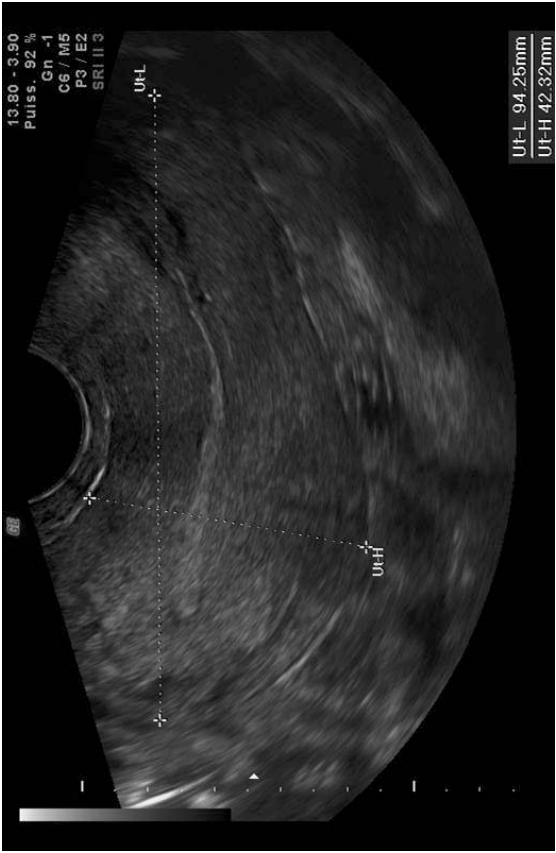

Photo 1

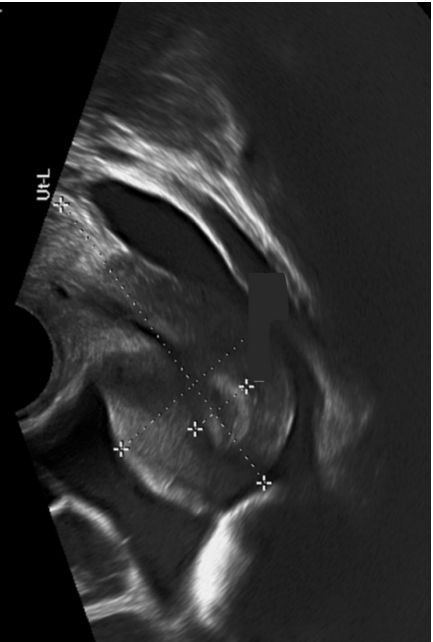

Photo 5

Photo 4



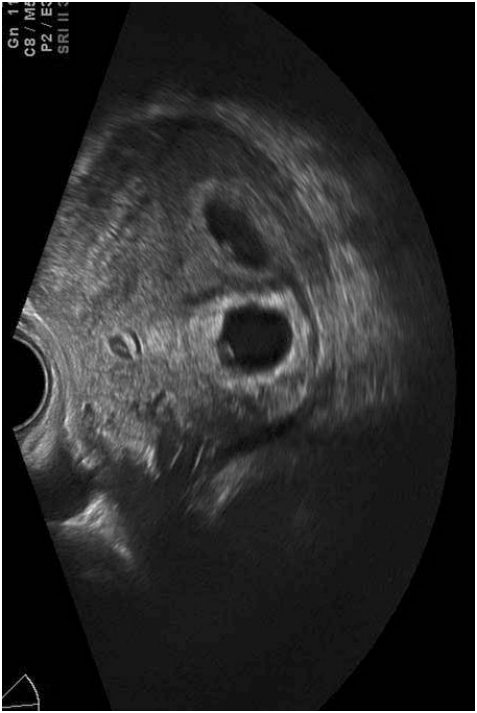

Photo 3

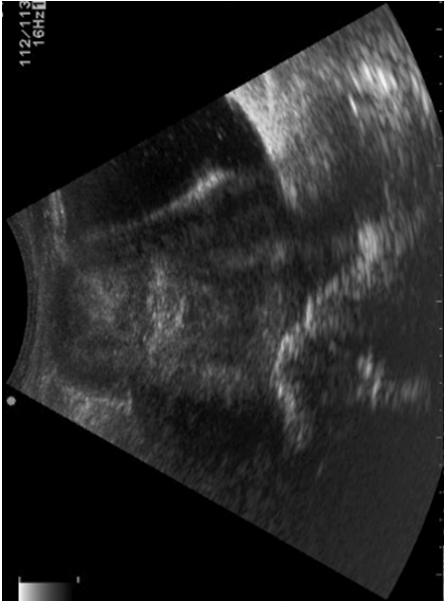

Photo 6

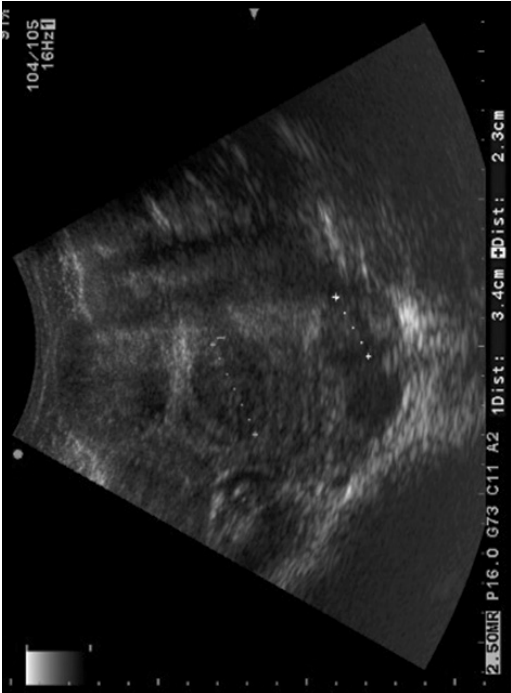

Photo 7

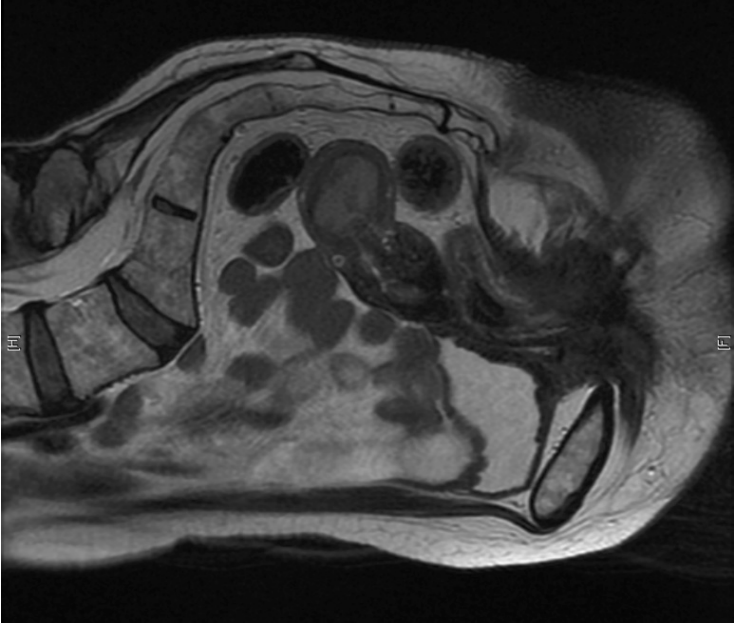

Photo 8

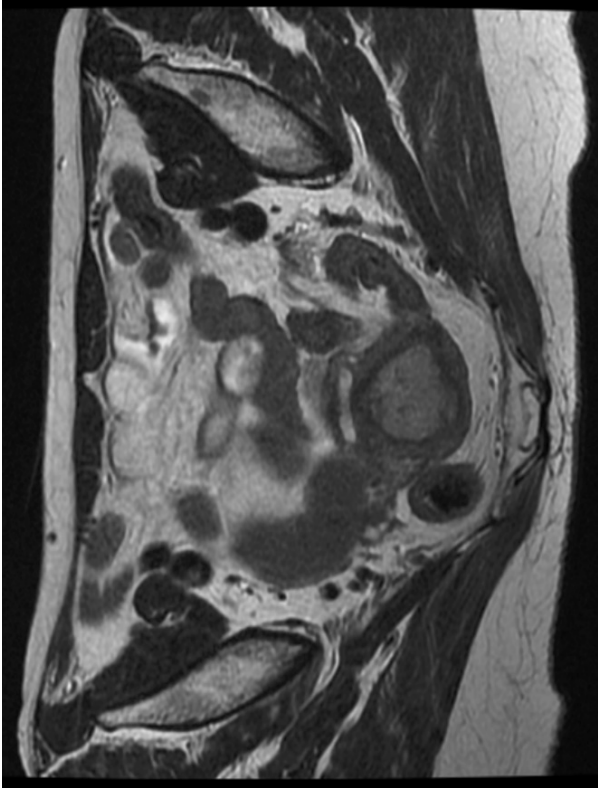

Photo 9

IV

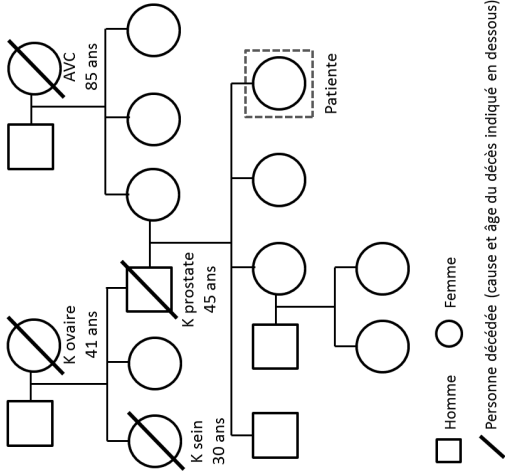

Photo 10



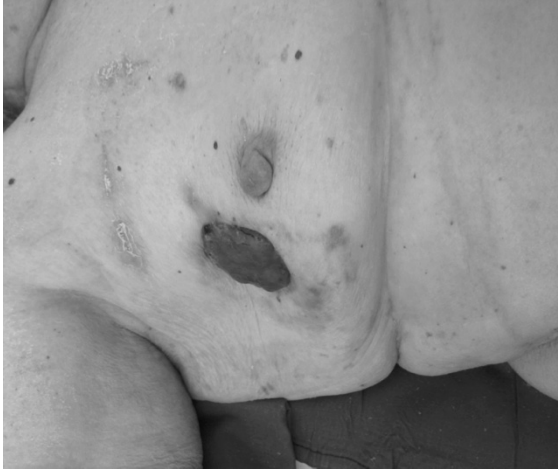

Photo 11

Photo 12

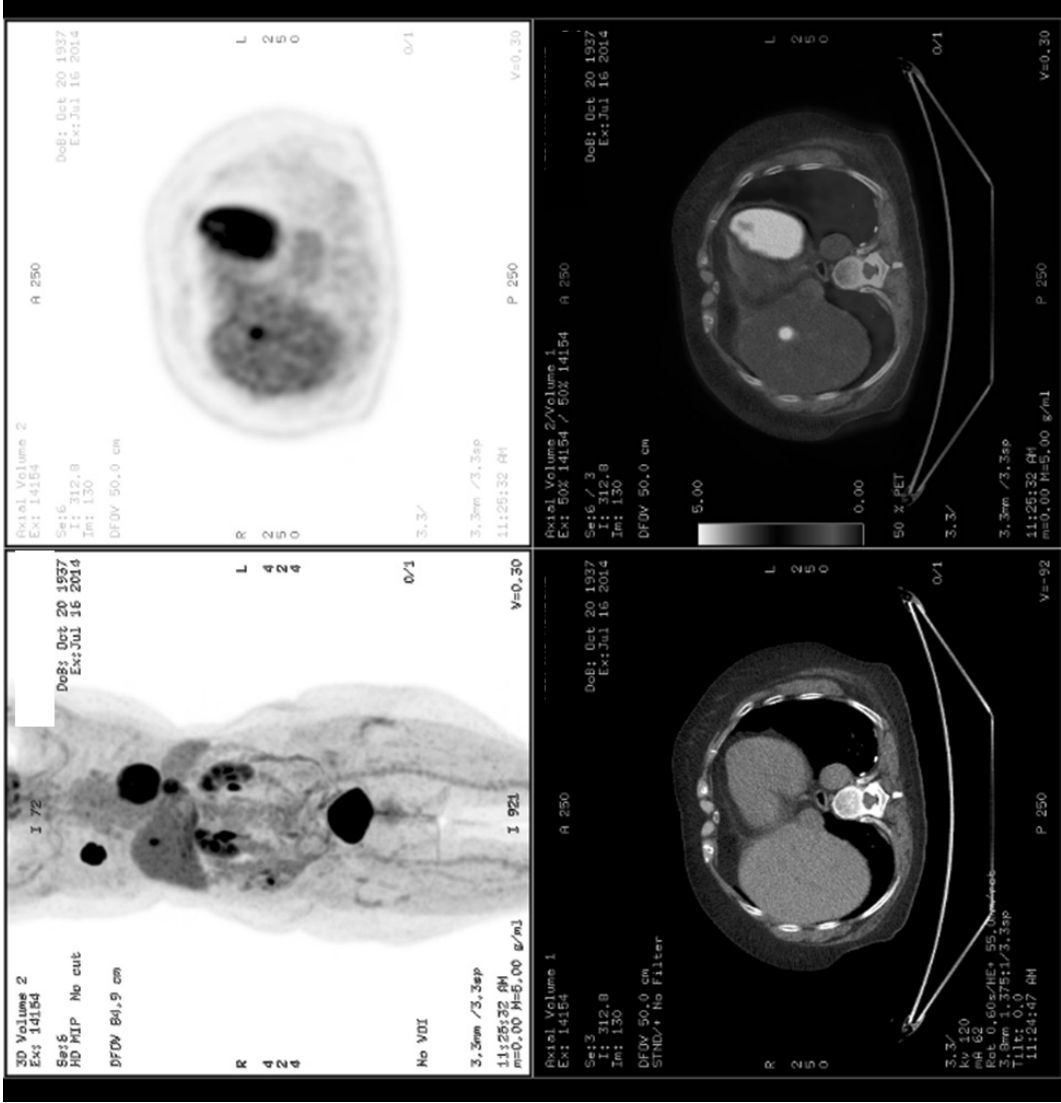

Sein gauche
Cranio-caudal



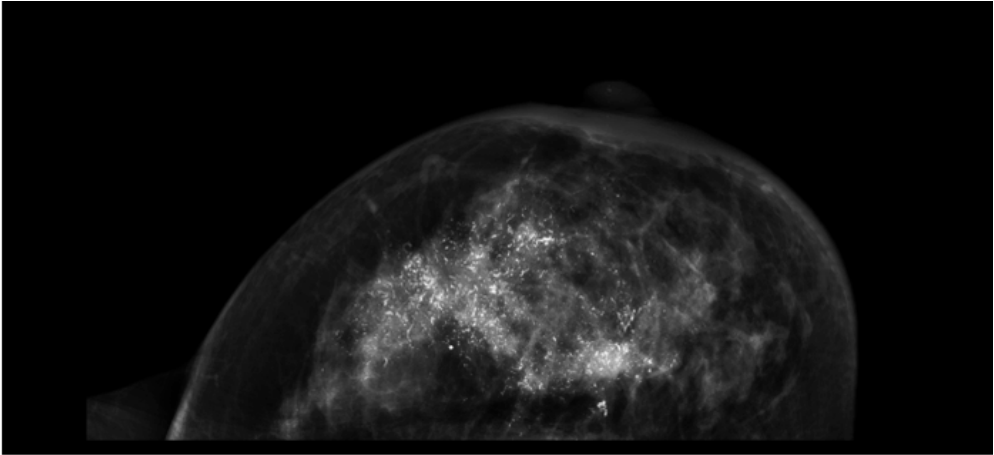

Sein gauche
Médio-latéral



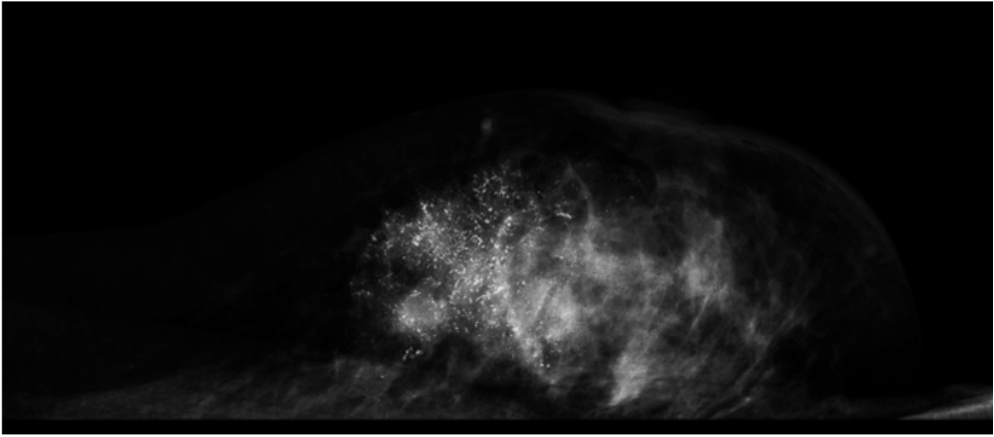

Sein droit
Médio-latéral

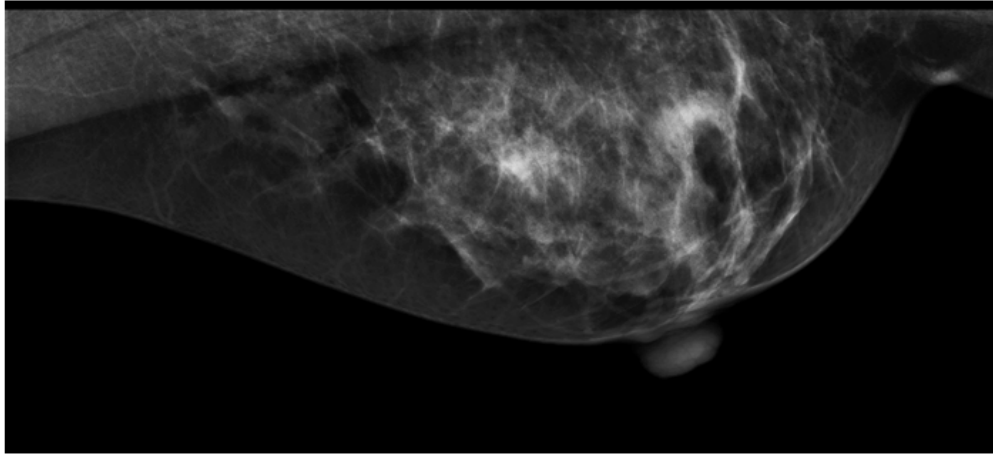

Photo 13

V



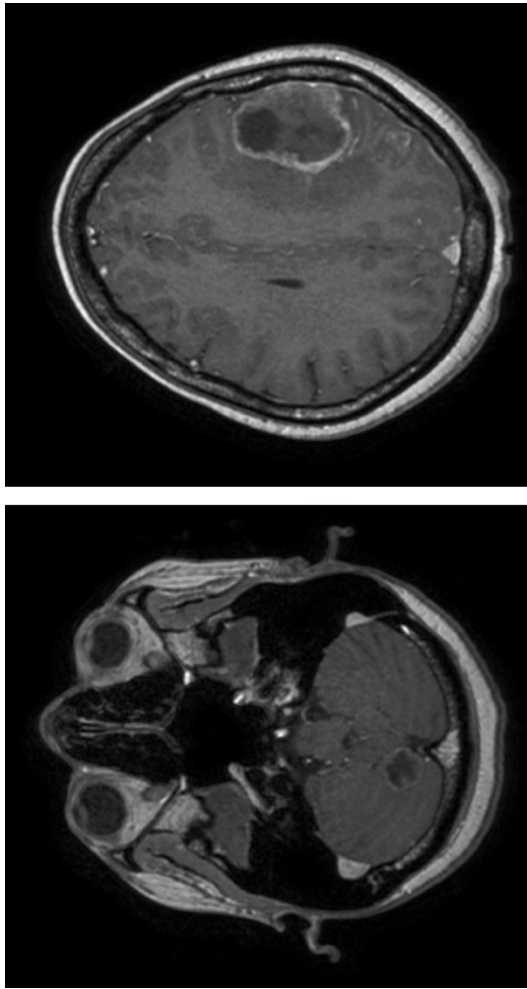

Photo 14

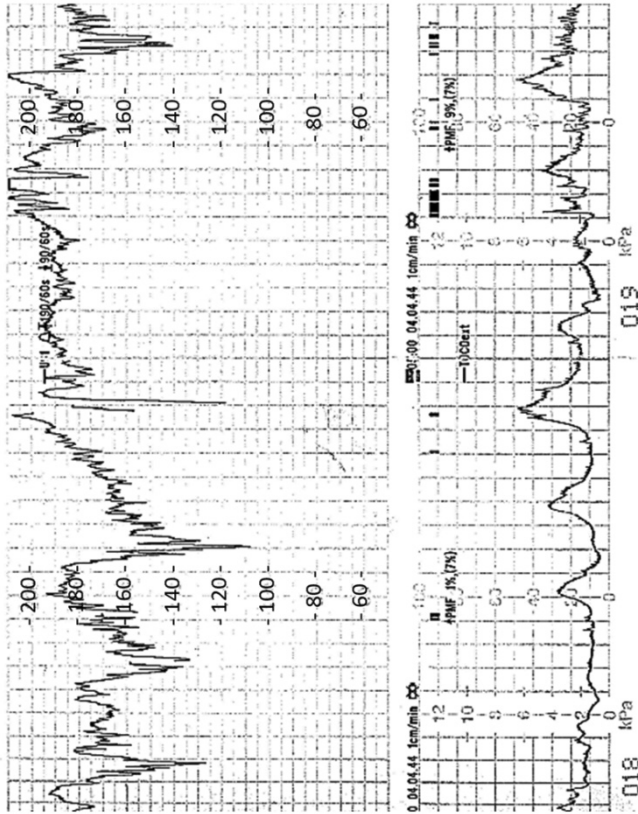

Photo 16



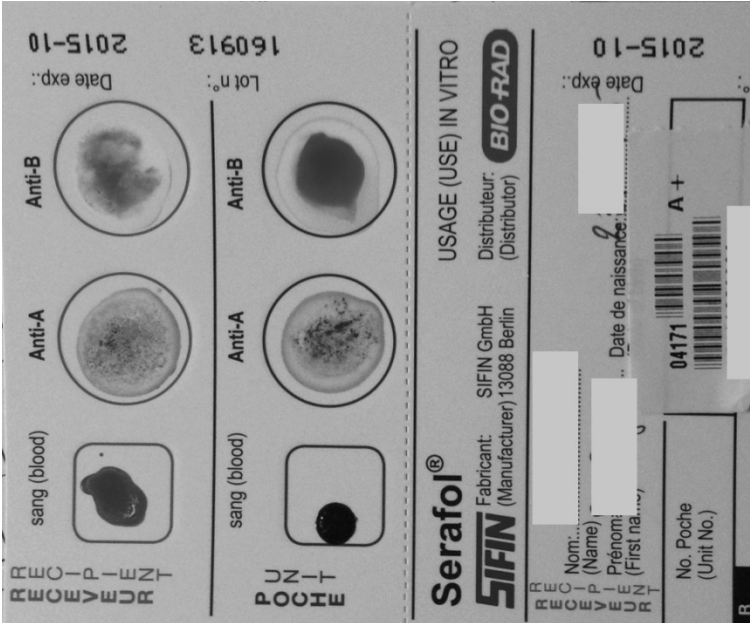

Photo 15

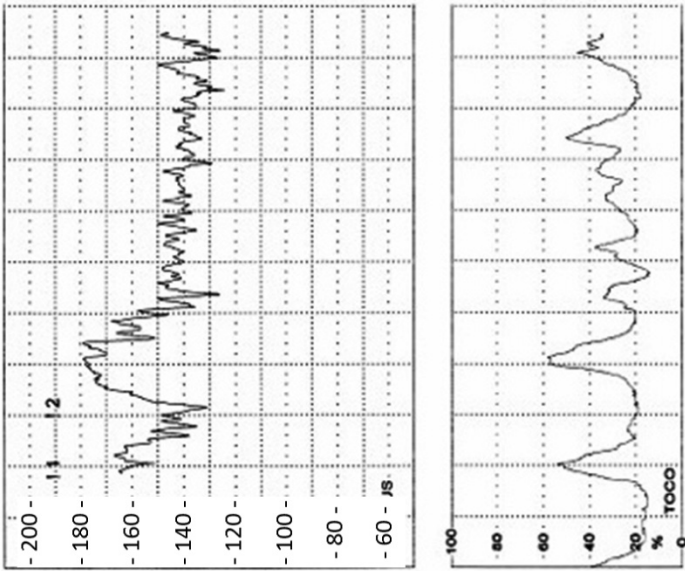

Photo 17

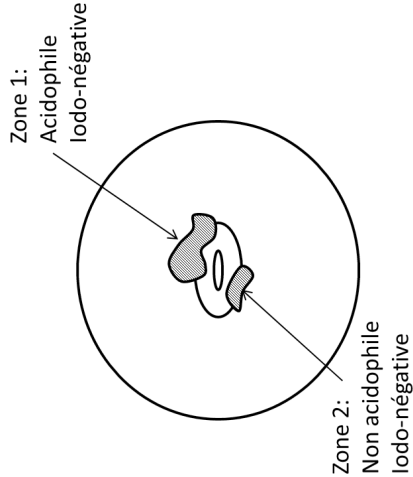

Photo 20

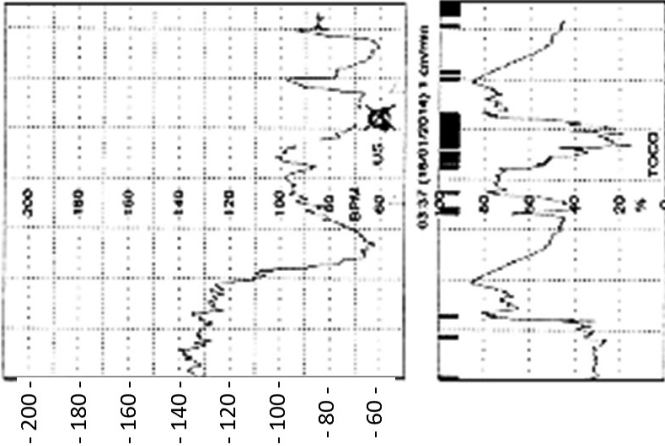

Photo 18



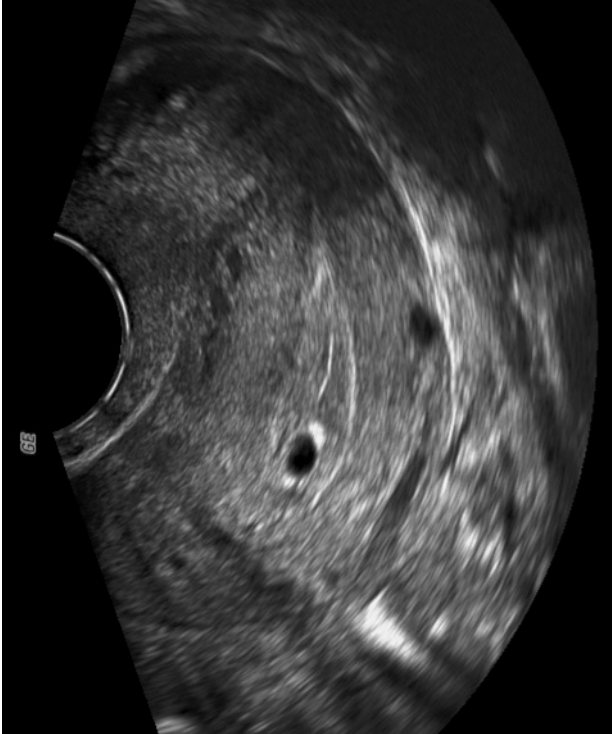

Photo 19

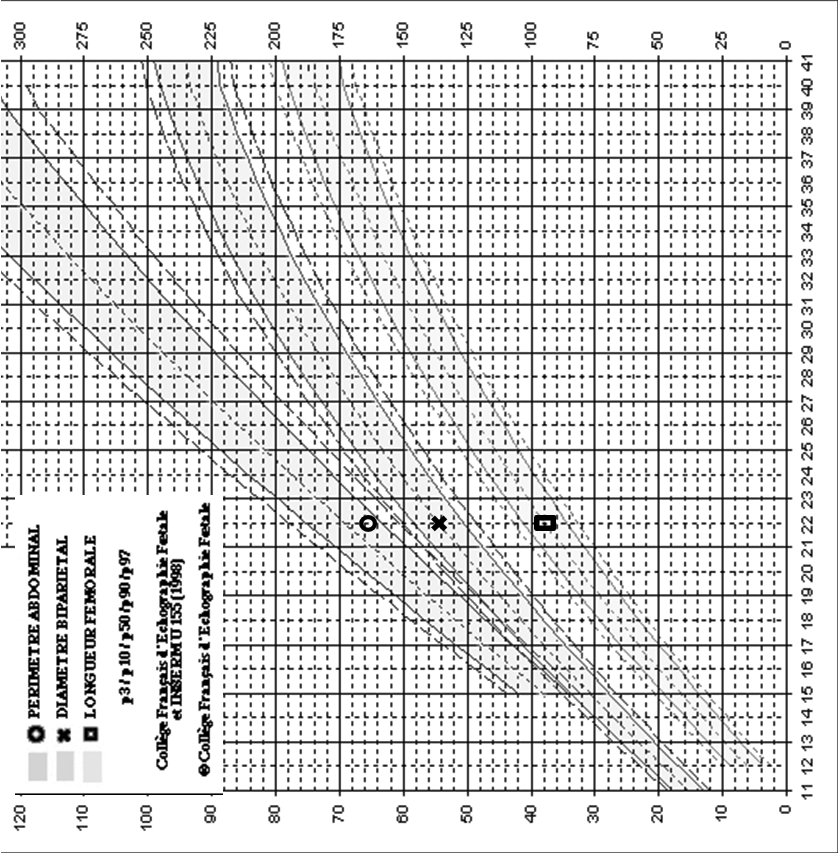

Photo 21

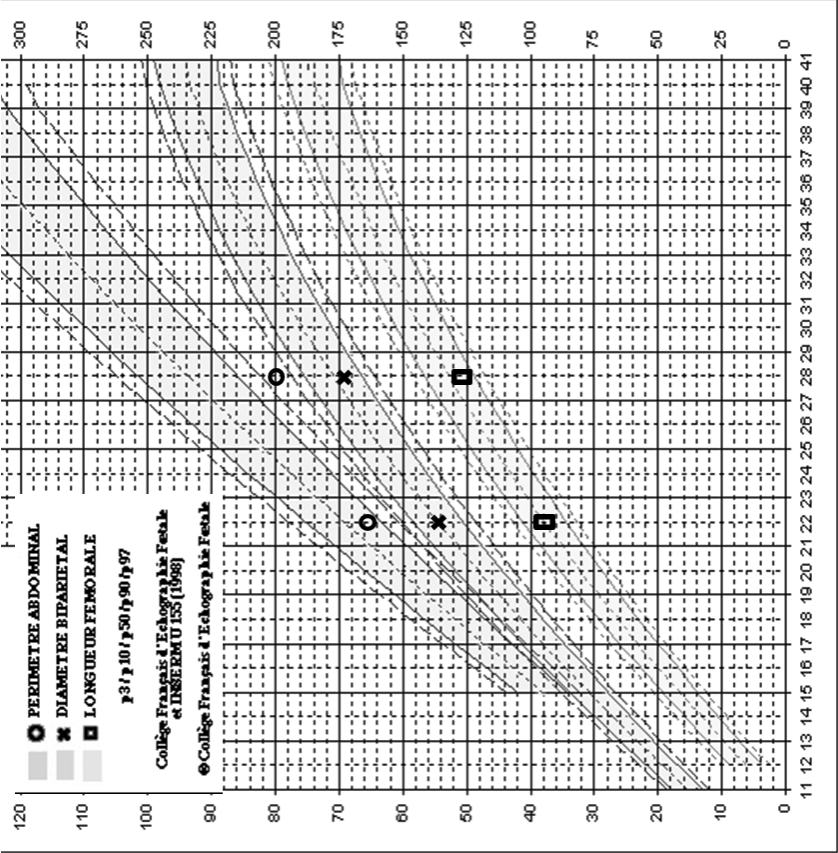

Photo 22



C = Contrôle
T = Test
Photo 23



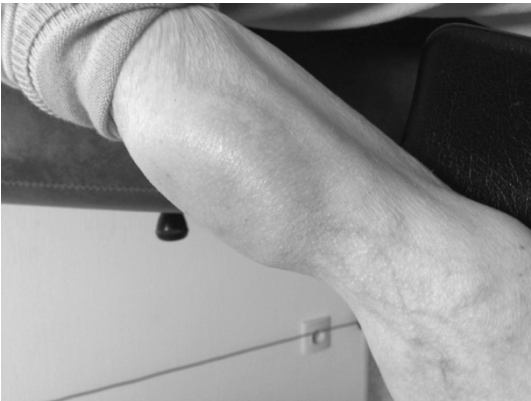

Photo 25

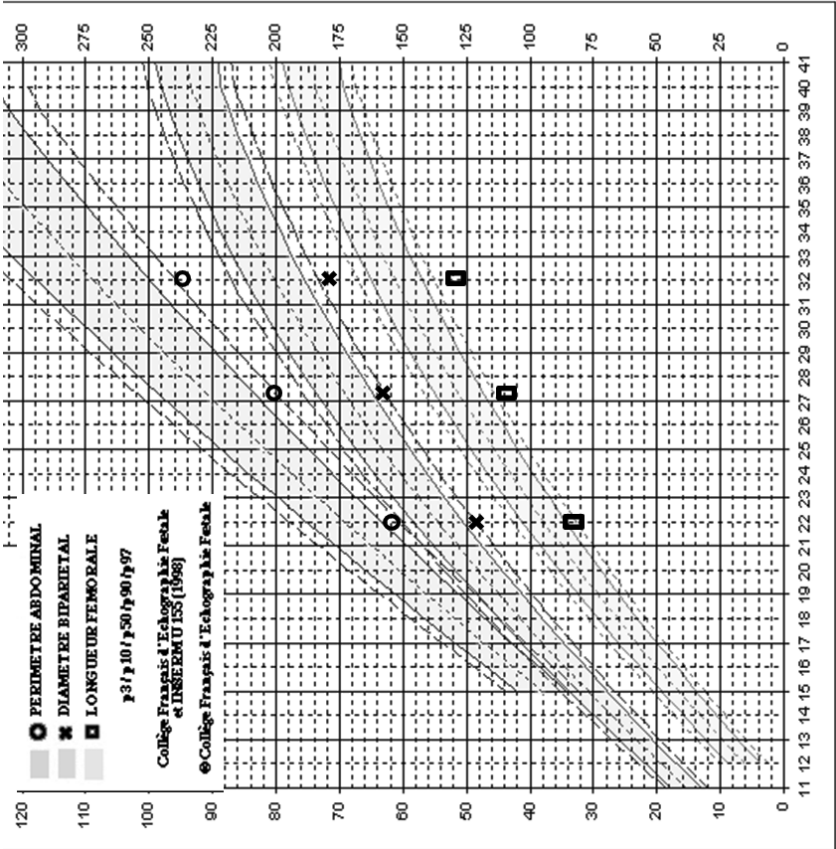

Photo 24

Photo 26

ICONOGRAPHIES LÉGENDEES

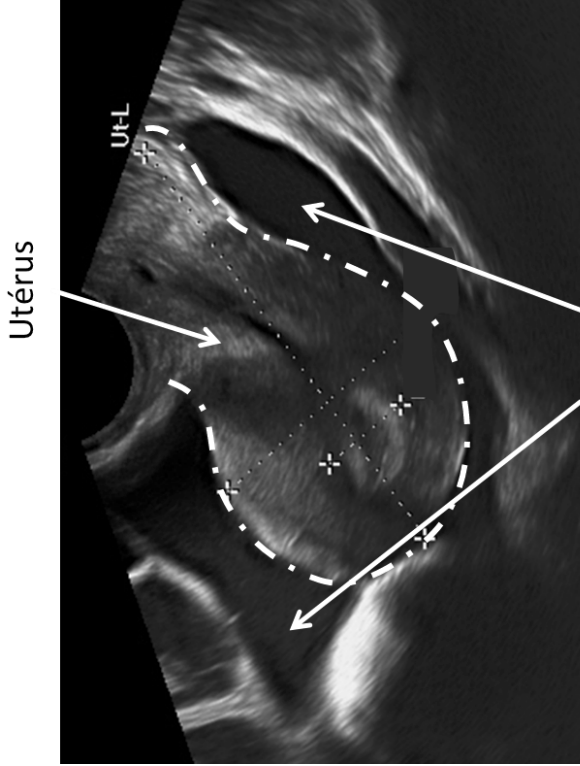

Photo 5 légendée

Bord plat en haut du cliché = sonde abdominale

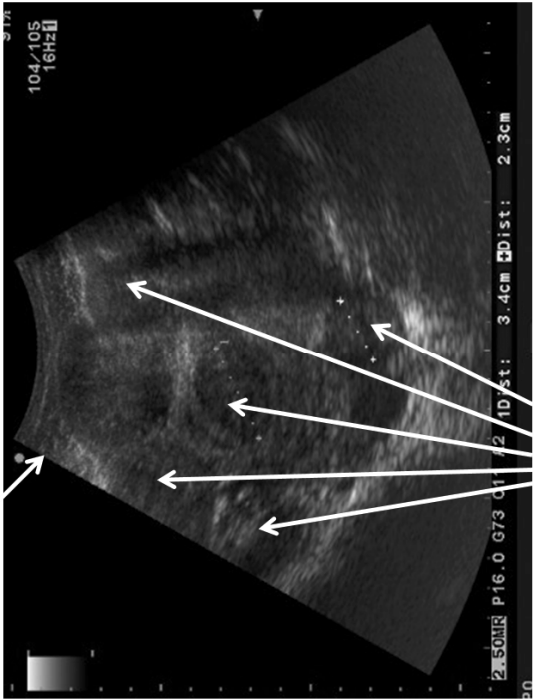

Photo 6 et 7 légendées

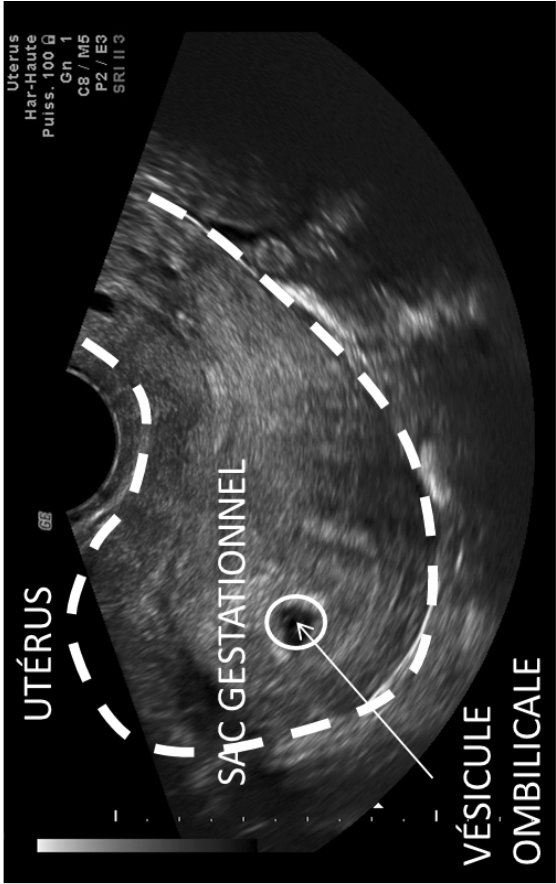

Photo 2 légendée

Endomètre Vessie pleine





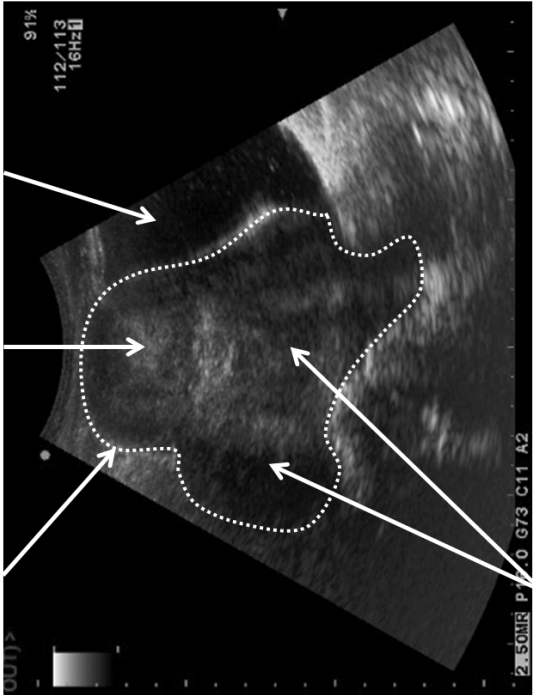

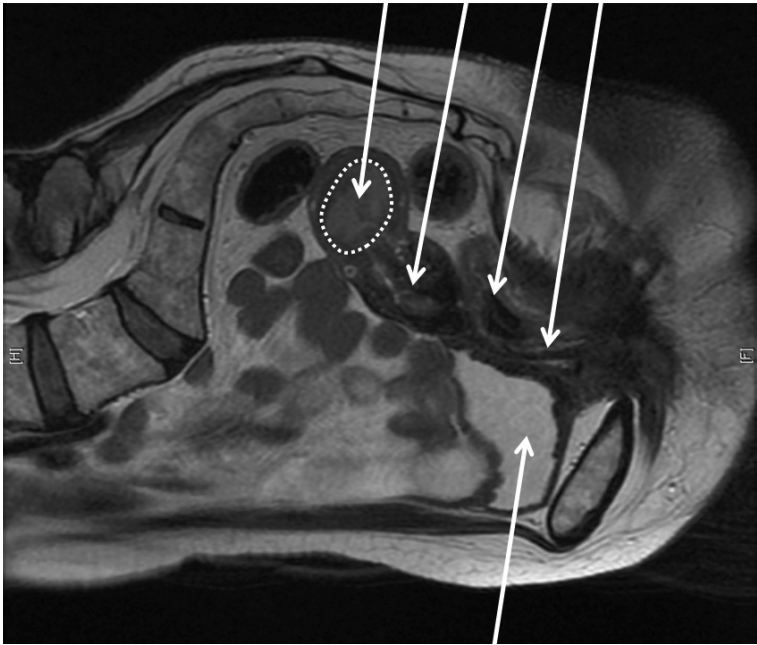

Cancer
Utérus
Rectum
Vagin
Vessie

Photo 8 légendée



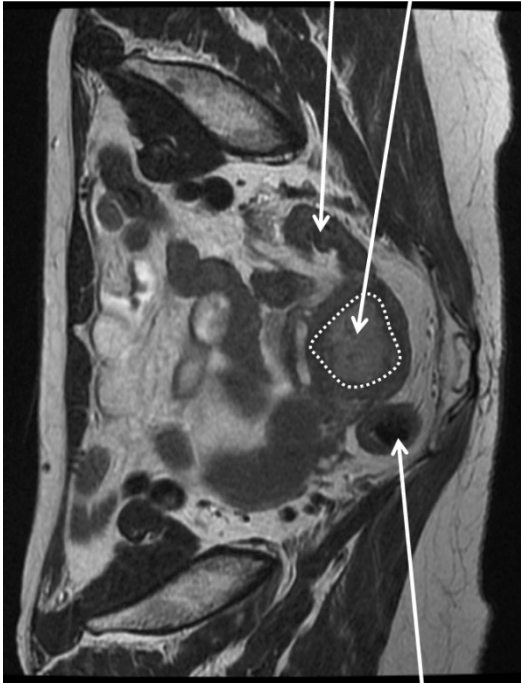

Rectum
Trompe
Cancer

Photo 9 légendée

Fixation pathologique

Fixation physiologique

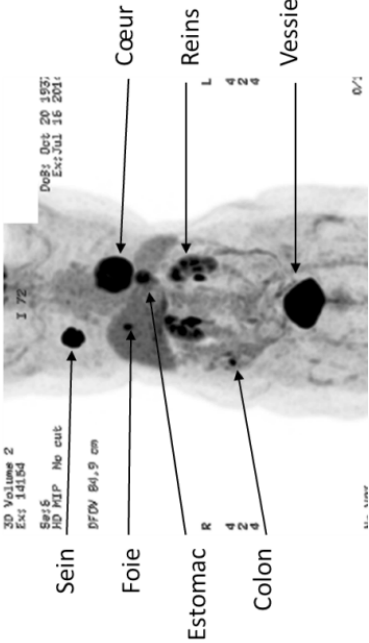

Photo 12 légendée

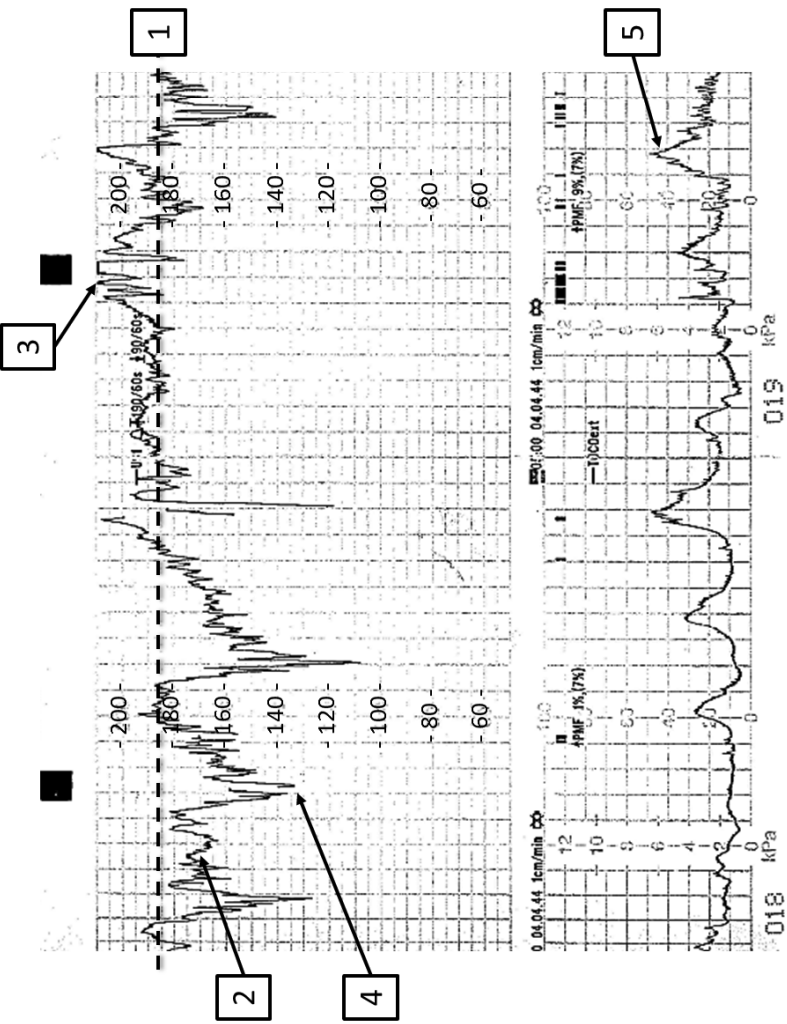

Photo 16 légendée